garrepelly padma

10/01/2021 12:53:35

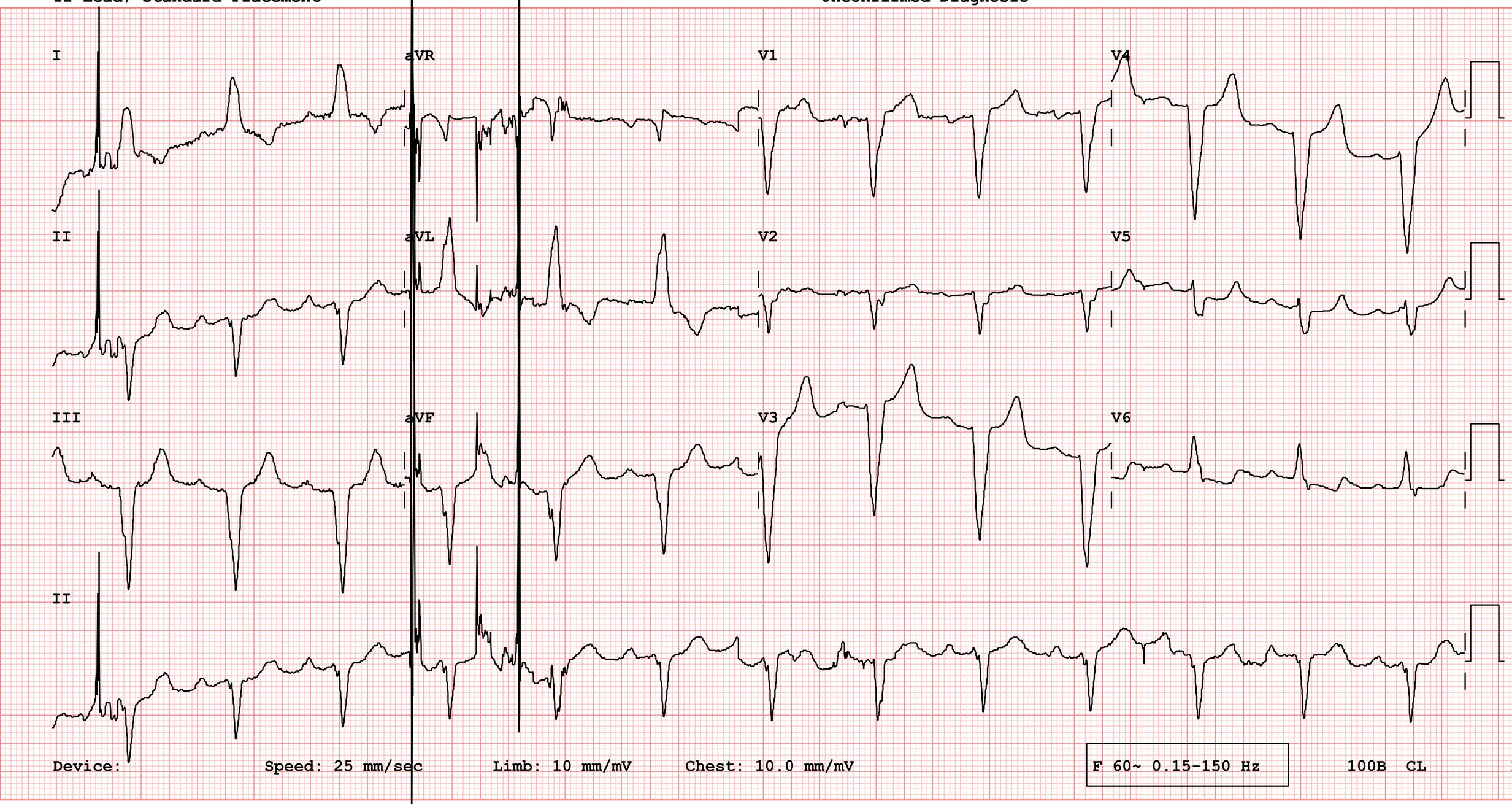
60 Years Female SRINIVASA HEART CENTRE,HNK,WGL.

Rate	78	. SINUS RHYTHM.....normal P axis, V-rate 50- 99
RR	769	. BORDERLINE PROLONGED PR INTERVAL.....PR >202, V-rate 50- 90
PR	206	. LAE, CONSIDER BIATRIAL ENLARGEMENT.....P>80mS <-.15mV V1&>.25mV limb lds
QRSD	148	. LEFT BUNDLE BRANCH BLOCK.....QRSd>120, broad/notched R
QT	451	. BASELINE WANDER IN LEAD(S) I,II,aVR,aVF,V1,V2,V3,V4,V5
QTcB	514	
QTcF	492	
--AXIS--		
P	57	
QRS	-53	
T	118	

- ABNORMAL ECG -

12 Lead; Standard Placement

Unconfirmed Diagnosis



Device: Speed: 25 mm/sec Limb: 10 mm/mV Chest: 10.0 mm/mV F 60~ 0.15-150 Hz 100B CL P?